Foot & Ankle Orthopedic Surgeon / Limb Lengthening & Deformity Correction

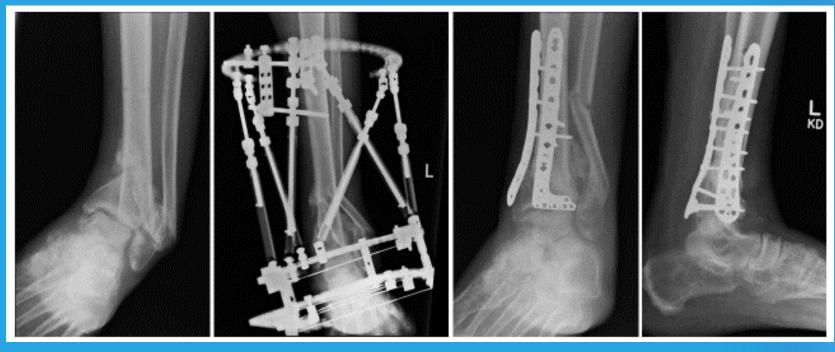

Distal tibia fracture deformity

Diabetic with a history of a distal tibia fracture that failed to heal and was complicated by infection. He presented seven months after his fracture with a rigid deformity. A staged approach was used to realign the fracture using a Taylor Spatial Frame followed by removal and placement of two plates. Fracture healed and he is walking brace free.